1/8



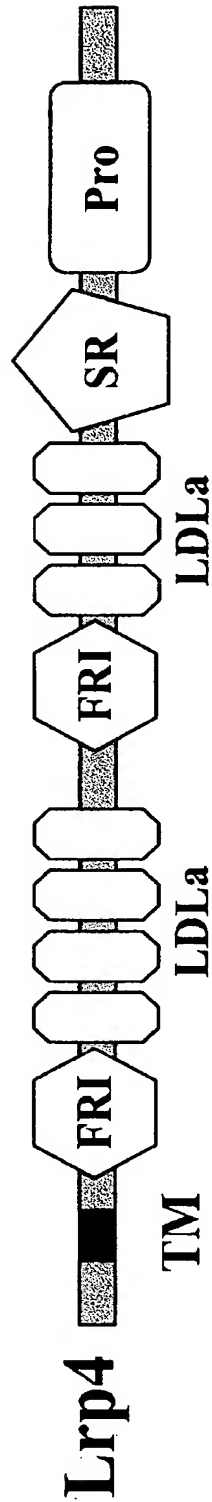

BEST AVAILABLE COPY

FIG. 1

2/8

**Lrp4****Shh****HIND-  
BRAIN**  **SPINAL  
CORD**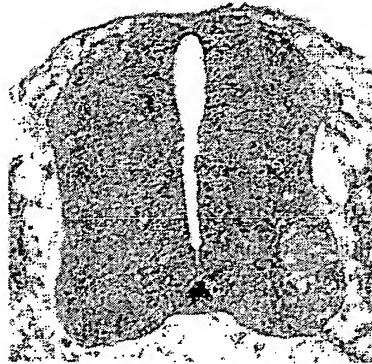  **FIG. 2**

3/8

**Lrp4** **TH** **Shh**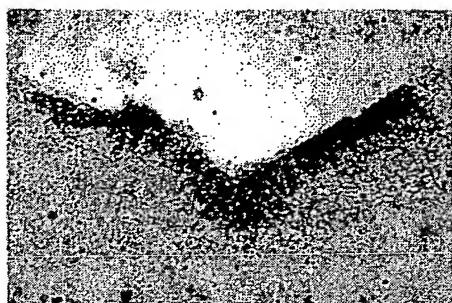 **NCAM** **FIG. 3**

4/8

## VENTRAL MIDBRAIN

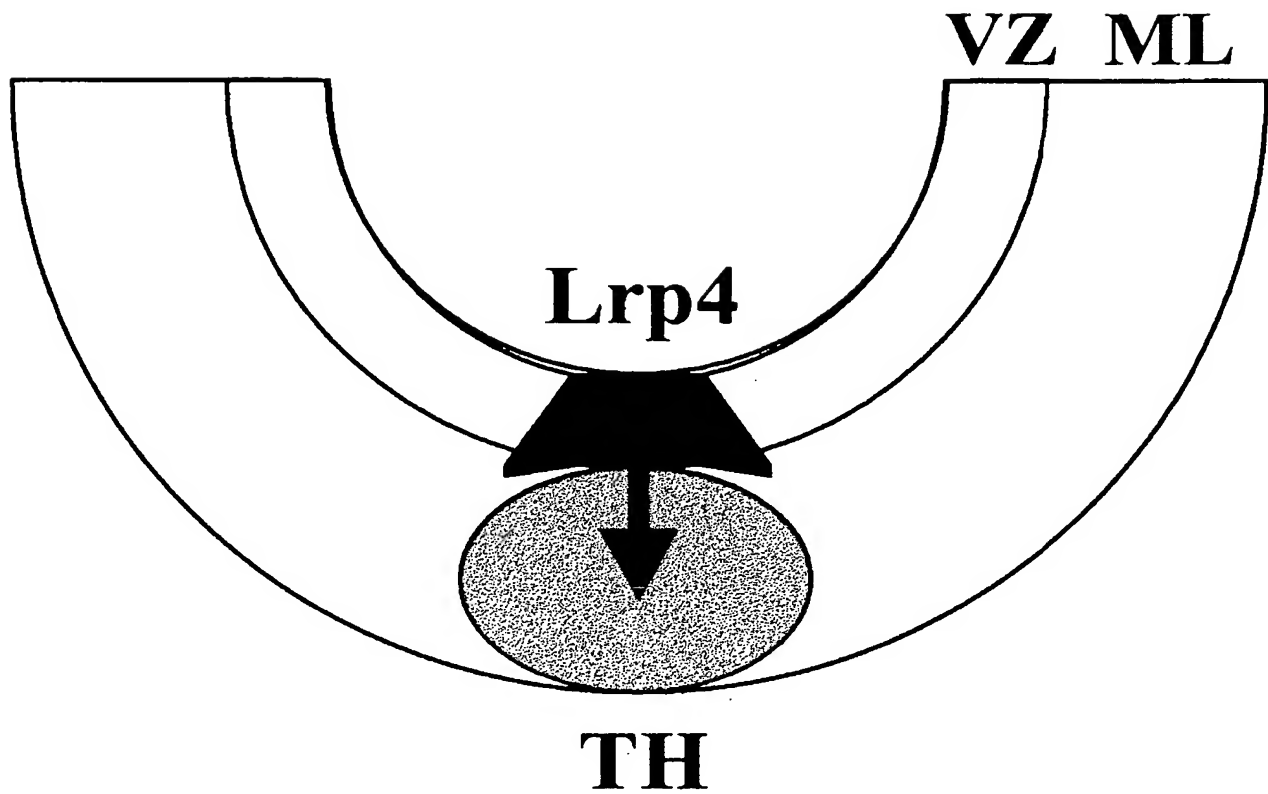

FIG. 4

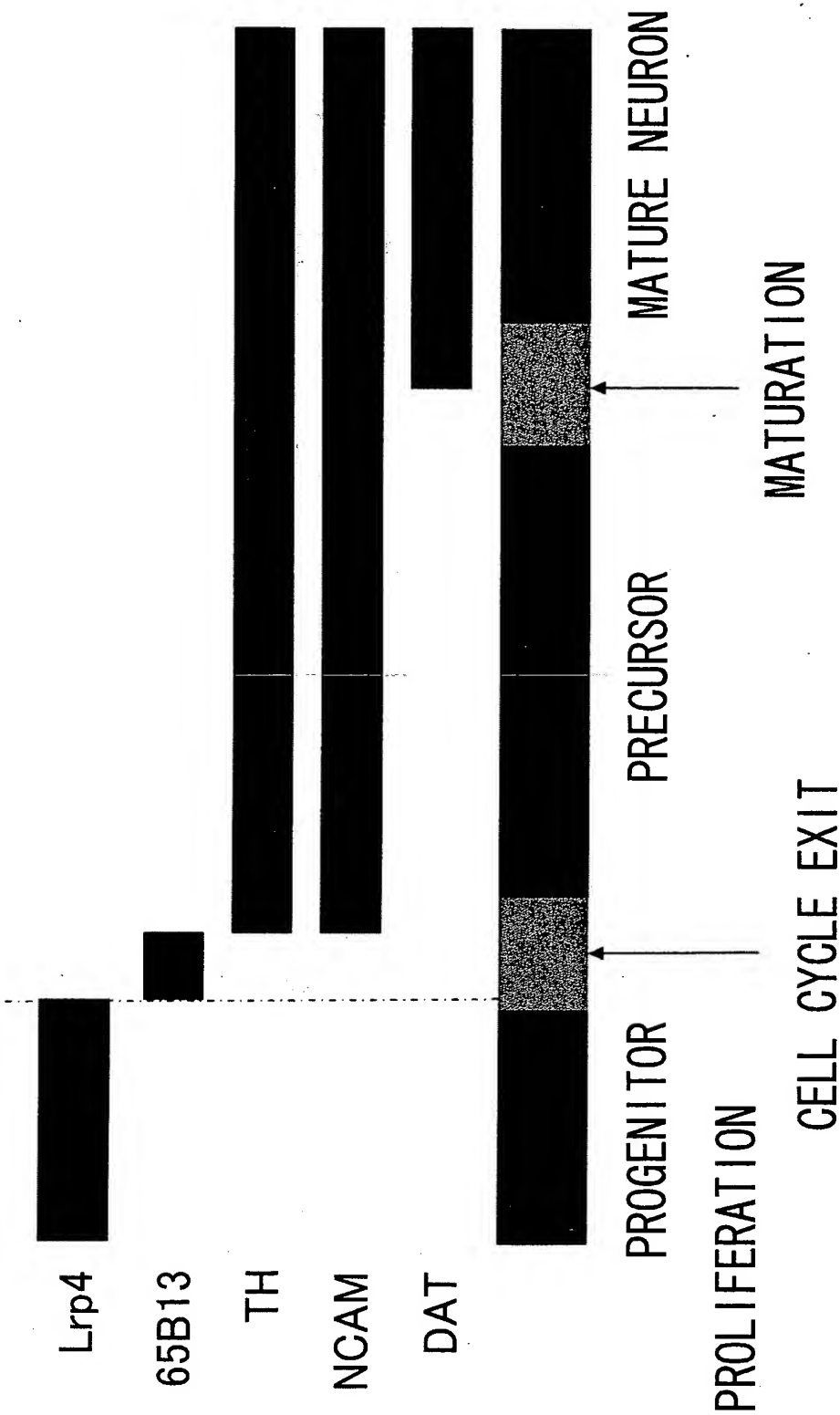

FIG. 5

6/8

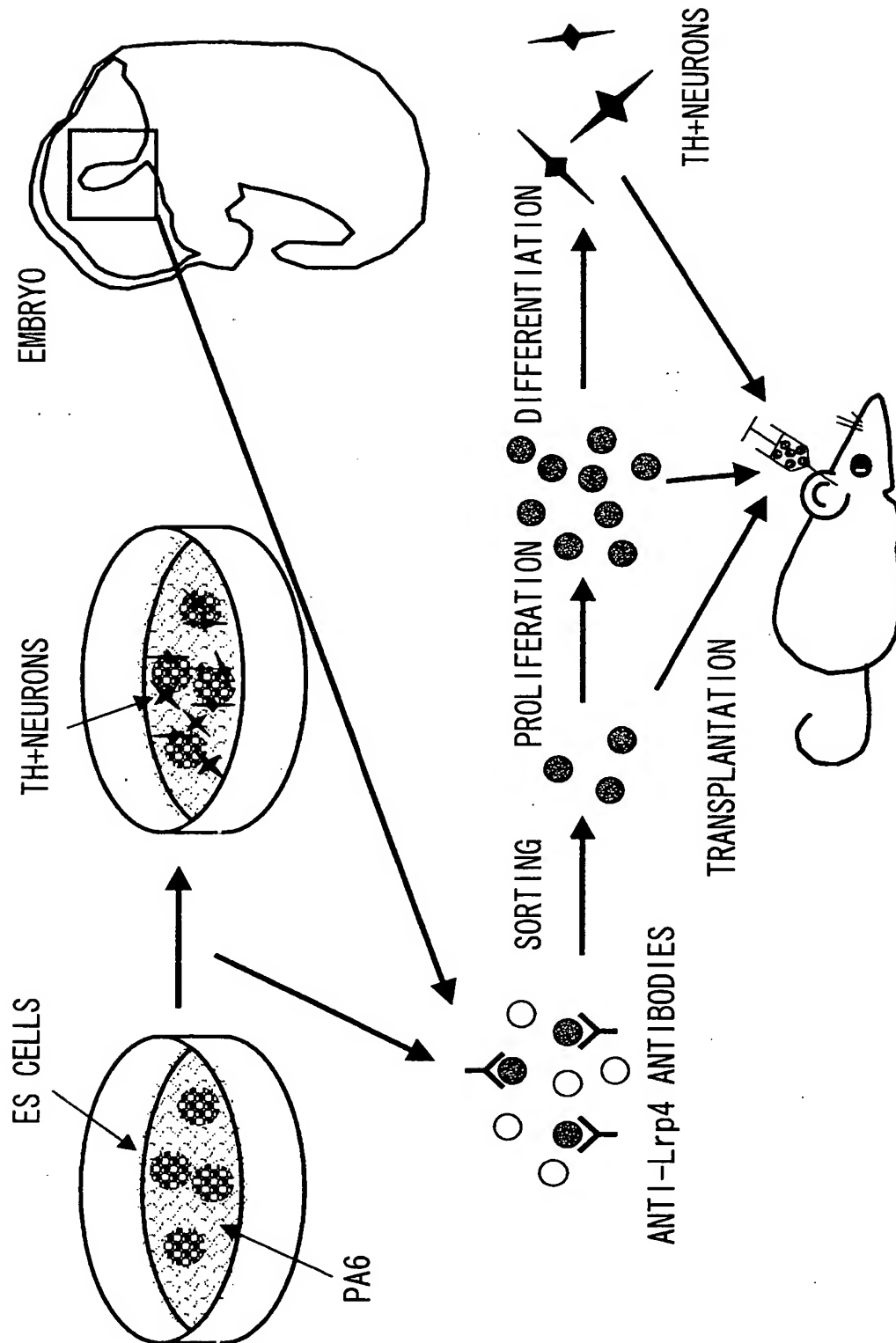

FIG. 6

7/8



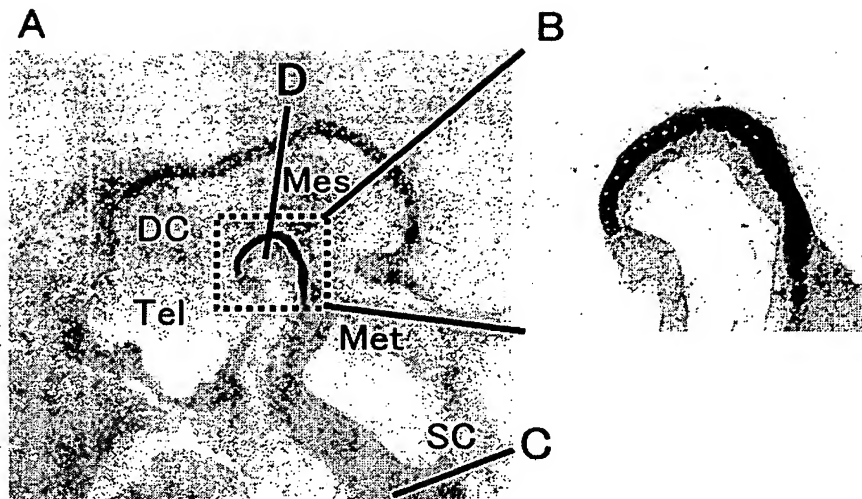

C. SPINAL CORD

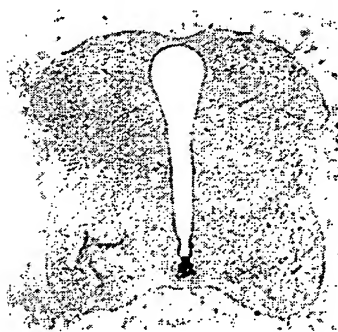

D. MIDBRAIN  
Lrp4

TH



Shh

FIG. 7

8/8

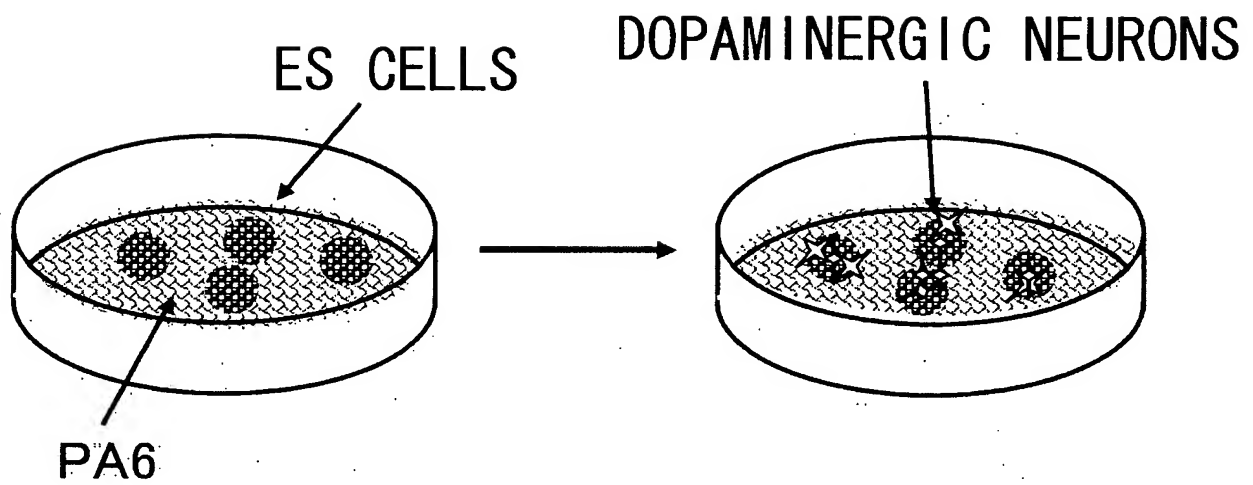

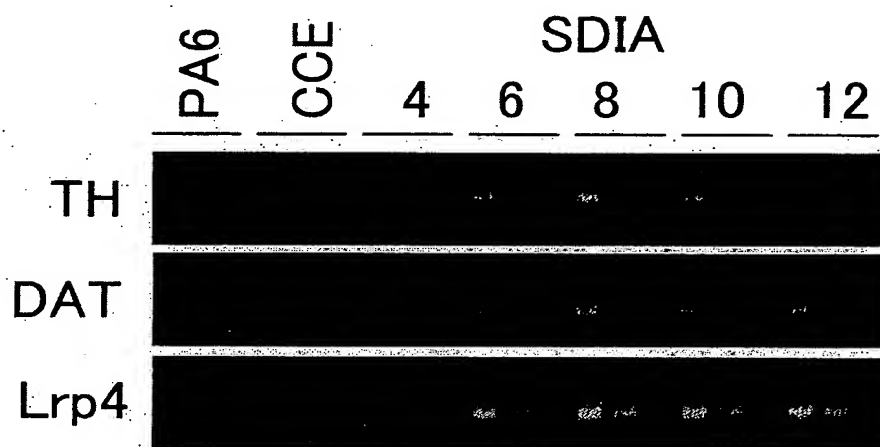

FIG. 8



**This Page is Inserted by IFW Indexing and Scanning  
Operations and is not part of the Official Record**

**BEST AVAILABLE IMAGES**

Defective images within this document are accurate representations of the original documents submitted by the applicant.

Defects in the images include but are not limited to the items checked:

☐ **BLACK BORDERS**

☐ **IMAGE CUT OFF AT TOP, BOTTOM OR SIDES**

☒ **FADED TEXT OR DRAWING**

☒ **BLURRED OR ILLEGIBLE TEXT OR DRAWING**

☐ **SKEWED/SLANTED IMAGES**

☐ **COLOR OR BLACK AND WHITE PHOTOGRAPHS**

☐ **GRAY SCALE DOCUMENTS**

☐ **LINES OR MARKS ON ORIGINAL DOCUMENT**

☐ **REFERENCE(S) OR EXHIBIT(S) SUBMITTED ARE POOR QUALITY**

☐ **OTHER:** \_\_\_\_\_

**IMAGES ARE BEST AVAILABLE COPY.**

**As rescanning these documents will not correct the image problems checked, please do not report these problems to the IFW Image Problem Mailbox.**